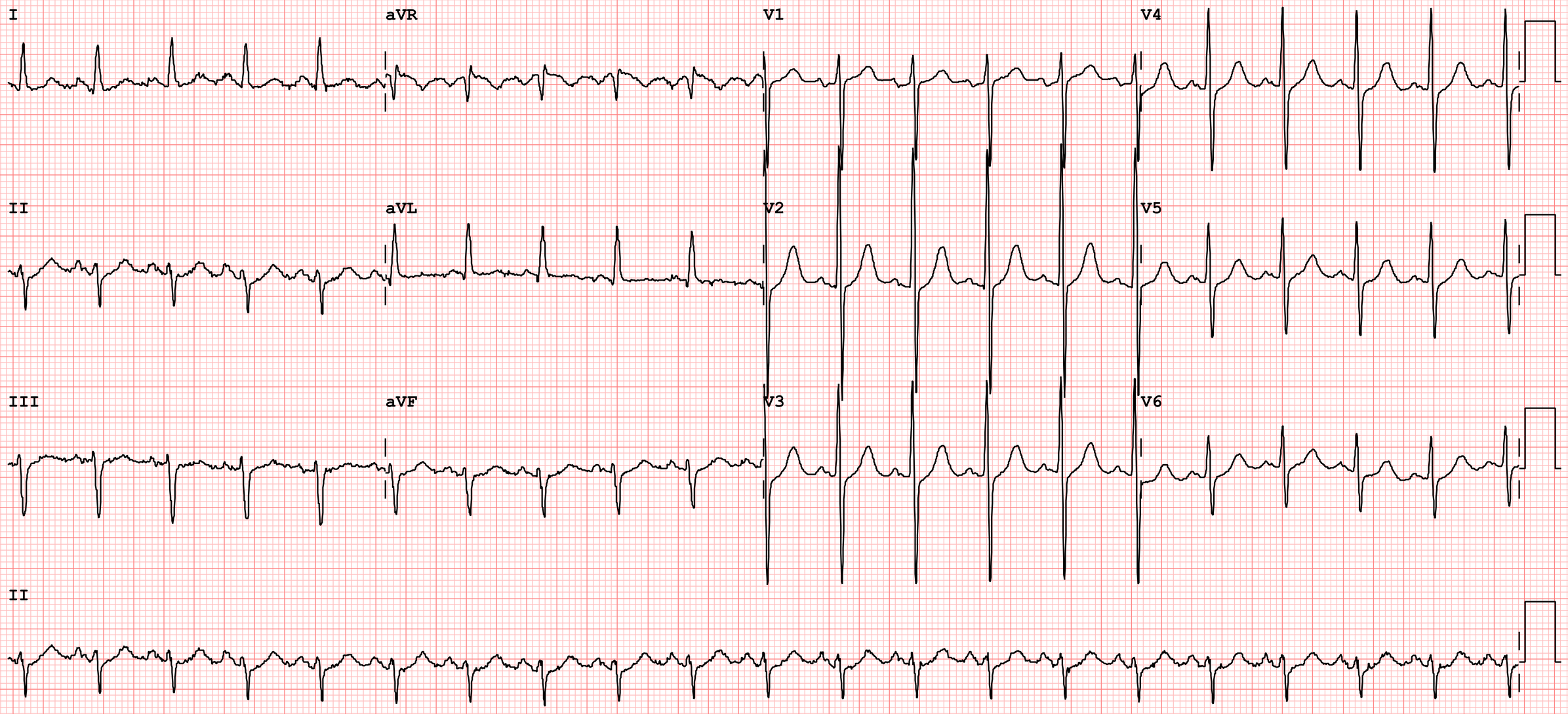
BOLLAMPALLI JANARDHANRAO 09/10/2020 15:50:51

70 Years Male SRINIVASA HEART CENTRE,HNK,WGL.

Rate	122	. SINUS TACHYCARDIA.....rate> 99
RR	492	. LEFT ANTERIOR FASCICULAR BLOCK.....axis(240,-40), init forces inf
PR	138	. ABNORMAL R-WAVE PROGRESSION, EARLY TRANSITION.....QRS area>0 in V2
QRSD	80	
QT	317	
QTcB	452	
QTcF	402	
--AXIS--		
P	45	
QRS	-42	
T	55	

- ABNORMAL ECG -

12 Lead; Standard Placement Unconfirmed Diagnosis



Device: Speed: 25 mm/sec Limb: 10 mm/mV Chest: 10.0 mm/mV F 60~ 0.15-150 Hz 100B CL P?